



JOURNAL OF APPLIED DENTAL AND MEDICAL SCIENCES

VOL .1 ISSUE:1 APR -JUN 2015

CASE REPORT

Prosthetic Rehabilitation of a Patient with Partial Maxillectomy with a Closed Hollow Bulb Obturator: A Case Report

Brajendra Singh Tomar ¹, Chandu GS², Siddharth Gupta ³, Ambika Shrivastava ⁴, Subhra Singh ⁵

ARTICLEINFO

Article history:
Received 1st May 2015
Received in revised form 31st May 2015
Accepted 5th June 2015

Keywords:

Squamous cell carcinoma,maxillectomy, Obturator,Maxillofacial Prosthesis

ABSTRACT

Preservation of remaining structures is a primary goal of prosthetic rehabilitation. Continuously applied stresses on the remaining tissues from a large, heavy obturator jeopardize the health of the tissues, compromise the function of the prosthesis, and affect patient comfort. Various techniques have been described for hollowing the bulb of an obturator after processing to reduce its weight; however, access to the inner aspects of the bulb is limited, preventing adequate control of thickness of the walls. This article describes a double-processing technique for an obturator to optimize the weight and thickness of the bulb.

INTRODUCTION

Ablative surgical therapy is frequently adopted for the control of malignancies and other abnormal growths within the maxillary sinuses. this creates an anatomic defect that allows the oral cavity, maxillary sinus. and nasal cavity to become one compartment. 1 the choice of rehabilitation depends upon the site, size, etiology, severity, age, and the patient's wishes. however, age, general medical condition of the patient, radiation therapy, anatomic complexity, possibility of recurrence, appearance of the area to be rehabilitated, complexity of the surgical procedure, and the patient's refusal to undergo further surgery may contraindicate surgical reconstruction.²⁻⁵ obturator prostheses are fabricated to seal congenital or acquired tissue openings and defects of the maxilla, and depending on the extent of the defect, this type of prosthesis may vary in size and shape. 6 the glossary of prosthodontic terms defines an obturator as "a maxillofacial prosthesis used to close a congenital or acquired tissue opening, primarily of the hard palate and/or contiguous alveolar/soft tissue structures.8 the traditional treatment sequence for a patient requiring a maxillectomy is the initial insertion of an immediate surgical obturator at the time of surgery or soon thereafter, an interim obturator used after

initial healing until the tissues are stabilized (approximately 3 months), and a definitive obturator prepared after the tissues have stabilized, with few appreciable changes. ⁹⁻¹⁰ interim obturator prosthesis is normally placed 7–10 days after surgery. ⁹⁻¹⁴as healing progresses, an interim obturator prosthesis is fabricated and extended further into the defect, with subsequent additions to improve the seal and retention. ¹³artificial replacement of the teeth And palate aids speech, mastication, esthetics, and morale. ¹³

Several methods have been described for open and closed

hollow bulb obturator fabrication. Both of these types of obturators are lightweight prostheses that can be easily tolerated by the patient. ^{6,15,16} However, open hollowbulb obturators often collect

mucous, food, and fluids and need numerous cleanings or a vent placement to eliminate accumulation in the hollow bulb. ¹⁷ Closed hollow bulb obturators, on the other hand, do not pool moisture, while still extending adequately into the defect. 18 To obtain a lightweight, closed hollow bulb obturator prosthesis, various materials and methods have

¹Post Graduate Student, ² Prof. and Head, ^{3,4} Reader, Department Of Prosthodontics, Rishiraj College Of Dental Sciences, Bhopal, India

⁵ Post Graduate student, Department of Periodontics, Rishiraj College Of Dental Sciences, Bhopal, India

^{*} Corresponding author. Dr. Brajendra Singh Tomar, Post Graduate Student, Department Of Prosthodontics, Rishiraj College Of Dental Sciences, Bhopal. E-mail address: dr. bjtomar@gmail.com

been advocated. Some of these materials include light-cured resin, ^{19,20} auto polymerizing acrylic resin, and silicone rubber. Silicone rubber, although advantageous in certain clinical situations, is porous in nature and has poor long-term durability, requiring replacement on a routine basis. ^{15,21} Visible light-polymerized resin. ²²⁻²³ has also been used; however, maximal

strength and long-term durability of these obturators

have not been assessed. Heat-processed acrylic resin has been proven to be one of the most durable, tissue compatible materials to date for the fabrication of this prosthesis.¹⁵

This clinical report describes a method for prosthetic rehabilitation of a patient with malignant melanoma of the palate following partial maxillectomy with a closed hollow interim obturator

CASE REPORT

A 48-year-old man was referred to the prosthetic department, requesting a obturator prosthesis. He had a history of squamous cell carcinoma of the left maxilla, which invaded the maxillary sinus on the left side. The tumor was resected in 2008 by subtotal maxillectomy. (fig. 1 & 2)

On examination, the maxillary arch was partially edentulous, with a wellhealed defect of the maxilla (Armany Class II maxillary defect).

A one-piece interim obturator prosthesis using the remaining natural teeth on the nonresected side for retention, support, and stability was fabricated to restore the physical separation of the oral and nasal cavities and the paranasal sinus. This would facilitate speech, deglutition, esthetics, and masticatory function.

PROCEDURE

- Maxillary and mandibular diagnostic impressions were made with irreversible hydrocolloid impression material (Zelgan plus- Dentsply) and casts were poured with dental stone (Type-III).(fig 3)
- Special trays were fabricated on these casts using acrylic resin (DPIcold cure).
- 3. Border moulding of the defect was done done with green stick compound(dentsply india). (fig 4)
- Putty viscosity polyvinylsiloxane impression material (3M ESPE, Express, U.S.A.) was used in increments to record the extension of the defect.(fig 5)
- Then, light viscosity polyvinylsiloxane impression material (3M ESPE, Express, U.S.A.) was used for making the wash impression and the master cast was obtained.(fig 6)

- For closed hollow bulb double layer thickness modeling wax was adapted to the defect area of the cast and a plaster index was made dewaxing and packing was done with heat cure acrylic resin (DPI).(fig 7)
- A lid is also prepared with heat cure acrylic resin and the lid is attached to closed bulb with autopolymerized acrylic resin. (fig 8)
- Base plate and occlusal rims were fabricated on the casts over the closed hollow bulb, Jaw relations was done and casts were articulated on 3 point articulator. (fig 9 & 10)
- The two parts of the obturator were attached togather with autopolymerized acrylic resin.
- Denture were processed after try-in of the waxed up dentures. (Fig 11,12,&13)

DISCUSSION

The management of patients with maxillofacial pathologies such as cysts and tumors often involves surgical resection of a substantial part of the jaws and teeth. Prosthodontic rehabilitation of such patients is critical to effectively restore form and function. Patient motivation and education about the type of prosthesis along with its limitations are the first steps toward a successful treatment. Intraoral prostheses for maxillary defects primarily consist of three types of obturators (surgical, interim, definitive) based on their intended use. Ability to reduce the weight of the prosthesis by hollowing the obturator is found to be beneficial²⁴. Several techniques have been advocated in the fabrication of hollow obturators. There even exist controversies regarding closed and open hollow obturators. The closed obturator is found to prevent percolation of fluid and decrease air space in the defect, however it is also found that fluids can be absorbed through the porosities in the acrylic resin seal and in such situations, patients are unable to clean the inner surface of the closed system. This unhygienic situation harbours the growth of microorganisms.²⁵ The material used in the fabrication of obturators should be biocompatible, impermeable, smooth and easily made. Numerous studies have been put forth in the literature for the fabrication of hollow obturator using variety of materials. Hollow obturators are made with acrylic resin in either open or closed configuration.26

This case report describes the fabrication of a closed hollow bulb obturator using plaster index and lid for controlling the thickness of hollow obturator walls is important to provide adequate strength and weight of the prosthesis.

CONCLUSION

This clinical report describes a method for prosthetic rehabilitation of a patient with partial maxillectomy with a closed hollow interim obturator. The procedure provides control of the thickness of the obturator section subsequently reducing the overall weight while providing a seamless, virtually water-tight seal of the prosthesis.

REFERENCES:

- Spiro RH, Strong EW, Shah JP: Maxillectomy and its classification. Head Neck 1997;19:309-314
- Comprehensive management of head and neck tumors, 2nd ed.
 In: Thawley SE, Batsakis JG, Lindberg RD, Panje WR, Donley S, editors. St. Louis: Elsevier; 1998. p. 526-7.
- McGuirt WF, Thompson JN. Surgical approaches to malignant tumors of the nasal septum. Laryngoscope 1984;94:1045-9.
- 4. Carcinomas of the head and neck. In: Jacobs C, editor. Boston: Kluwer Academic Publishers; 1990. p. 83-113, 235-7.
- Harrison DF. Total rhinectomy: A worthwhile operation?. J Laryngol Otol 1982;96:1113-23.
- Wu YL, Schaaf NG: Comparision of weight reduction in different designs of solid and hollow obturator prostheses. J Prosthet Dent 1989;62:214-217
- Beumer III J, Curtis TA, Marunick MT: Maxillofacial Rehabilitation: Prosthesis and Surgical Consideration (ed 1). St Loius, Ishiyaku Euro America, 1996. pp. 226-283
- Glossary of Prosthodontic Terms. J Prosthet Dent 2005;94:10-92
- Curtis TA, Beumer J 3rd. Restoration of acquired hard palate defects: Etiology, disability, and rehabilitation. In: Beumer J, Curtis TA, Marunick MT, editors. Maxillofacial rehabilitation: prosthodontics and surgical considerations. St. Louis: Ishiyaku Euro America; 1996. p. 225-84.
- Frame RT, King GE. A surgical interim prosthesis. J Prosthet Dent1981;45:108-10.
- Kouyoumdjian JH, Chalian VA. An interim obturator prosthesiswith duplicated teeth and palate. J Prosthet Dent 1984;52:560-2.
- Wolfaardt JF. Modifying a surgical obturator prosthesis into an interim obturator prosthesis: A clinical report. J Prosthet Dent1989;62:619-21.
- DaBreo EL, Chalian VA, Lingeman R, Reisbick MH. Prostheticand surgical management of osteogenic sarcoma of the maxilla. J Prosthet Dent 1990;63:316-20.

14.

 Kaplan P. Stabilization of an interim obturator prosthesis using adenture duplicator. J Prosthet Dent 1992;67:377-9.

- Brown KE: Clinical considerations improving obturator treatment. J Prosthet Dent 1970;24:461-466
- Desjardins RP: Obturator prosthesis design for acquired maxillary defects. J Prosthet Dent 1978;39:424-435
- McAndrew KS, Rothenberger S, Minsley GE: An innovative investment method for the fabrication of a closed hollow obturator prosthesis. J Prosthet Dent 1998;80:129-132
- Phankosol P, Martin JW: Hollow obturator with removable lid. J Prosthet Dent 1985;54:98-100
- Benington IC, Lappin C, Linden GJ, et al: The clinical success and periodontal evaluation of patients rehabilitated with lightcured obturators. J Oral Rehabil 1996;23:135-138
- Kocacikli M, Yalug S, Yazicioglu H, et al: Fabricating a hollow obturator with visible light-cured resin system. J Prosthodont 2008;17:596-598
- Taicher S, Rosen AG, Arbree NS, Bergen SF, Levy M, Lepley JB. A technique for fabrication of polydimethylsiloxaneacrylic resin obturators. J Prosthet Dent 1983;50:65-8.
- Benington IC. Light-cured hollow obturators. J Prosthet Dent 1989;62:322-5.
- Polyzois GL. Light-cured combination obturator prosthesis. J Prosthet Dent 1992;68:345-7.
- Phankosol P, Martin JW. Hollow obturator with removable lid. JProsthet Dent. 1985 Jul; 54(1):98-100.
- Alva H, Prasad K, Prasad A, Prosthodontic Rehabilitation Of A Patient With Hollow Bulb Obturator: A Case Report Nujhs.2012 June;2(2):60-62.

How to cite this article: Tomar BS, Chandu GS, Gupta S, Shrivastava A, Singh S. Prosthetic Rehabilitation of a Patient with Partial Maxillectomy with a Closed Hollow Bulb Obturator: A Case Report. *J App. Dent. Med. Sci* 2015;1(1);7-11.

Source of Support: Nil, Conflict of Interest: None declared.

Figures

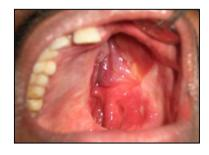

FIG 1: INTRA ORAL DEFECT

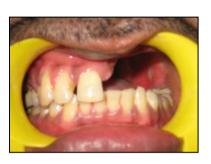

FIG 2: PRE OPERATIVE

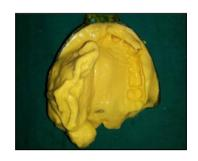

FIG 3: PRELIMINARY IMPRESSION

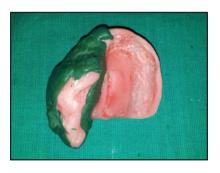

FIG 4: BORDER MOULDING OF THE DEFECT

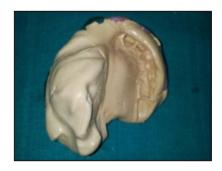

FIG 5: PUTTY IMPRESSION

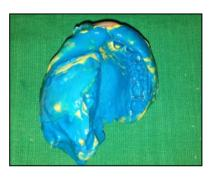

FIG 6: WASH IMPRESSION

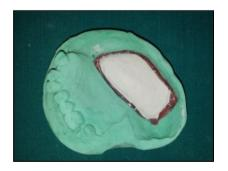

FIG 7: PLASTER INDEX

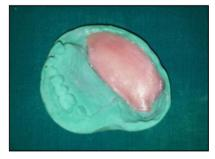

FIG 8: HEAT CURED ACRYLIC

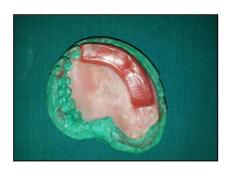

FIG 9: DENTURE BASE WITH

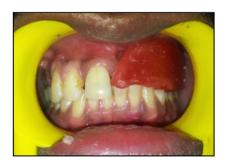

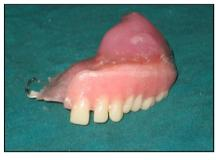

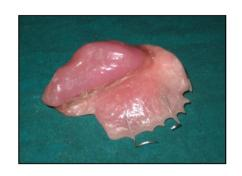

FIG 10: JAW RELATION FIG 11: TRY IN FIG 12: FINISHED PROSTHESIS

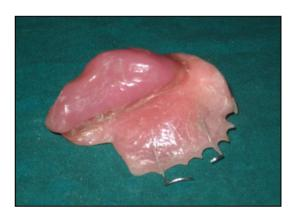

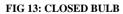



FIG 14: POST OPERATIVE